



Head - Scar Revision



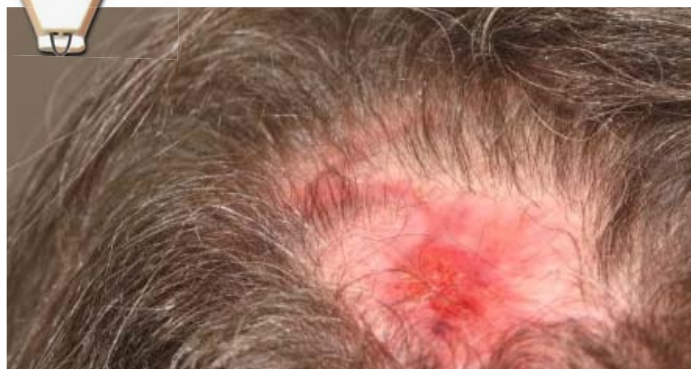

Scar following Mohs Surgery

Following Mohs surgery patient was unhappy with cosmetic results.



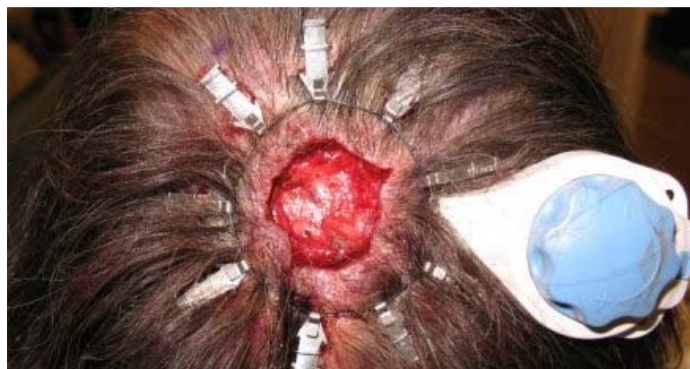

Post application of DermaClose

Following excision of the scar DermaClose was applied and tightened



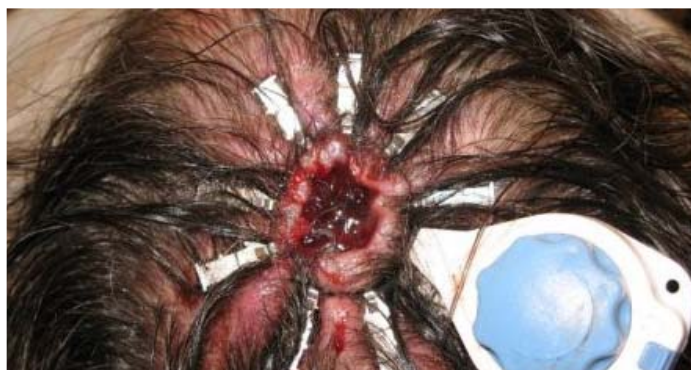

48 hours post-application

Patient returned to the office at 48 hours. The wound size was reduced and the tissue was lax.



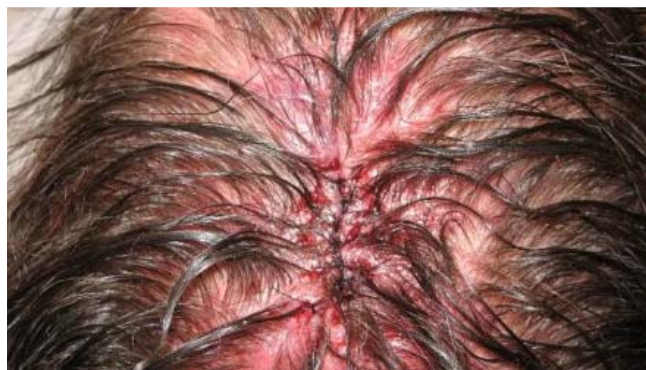

Closed at 48 hours

The wound was sutured closed at 48 hours post-application of DermaClose.

DERMAClose[®] RC
Continuous External Tissue Expander

WOUNDCARE[™]
TECHNOLOGIES
"Expanding Your Clinical Options"

Expanding your clinical options

www.dermaclose.com • (800)896-0436