



Feet - Post-amputation



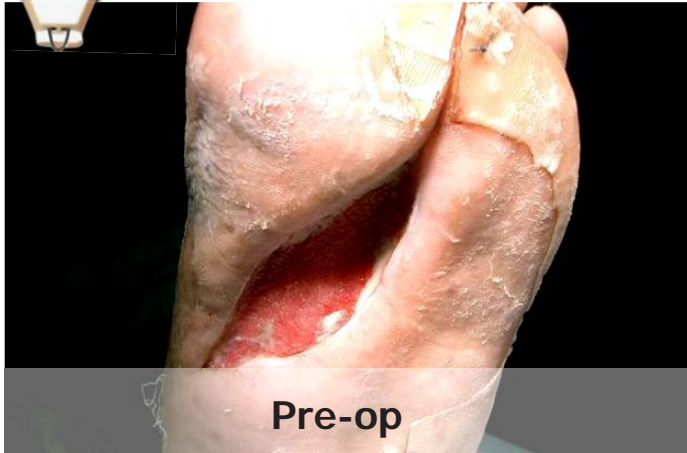

This wound was a result of complications following partial ray amputation. The wound was not progressing well.



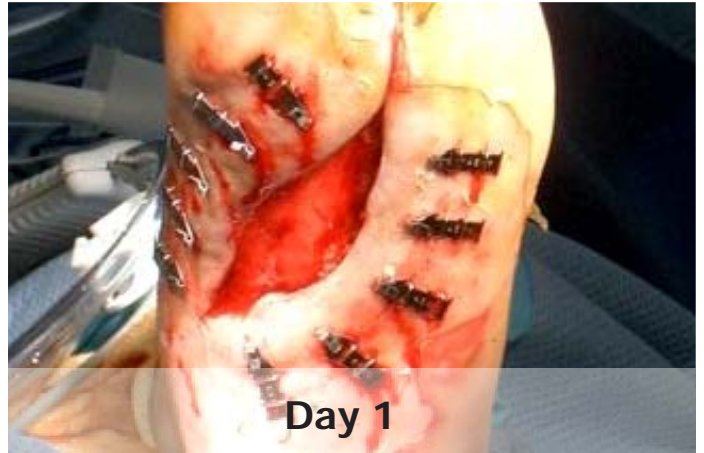

The wound was prepared for DermaClose application. The skin anchors were placed approximately 2cm apart.



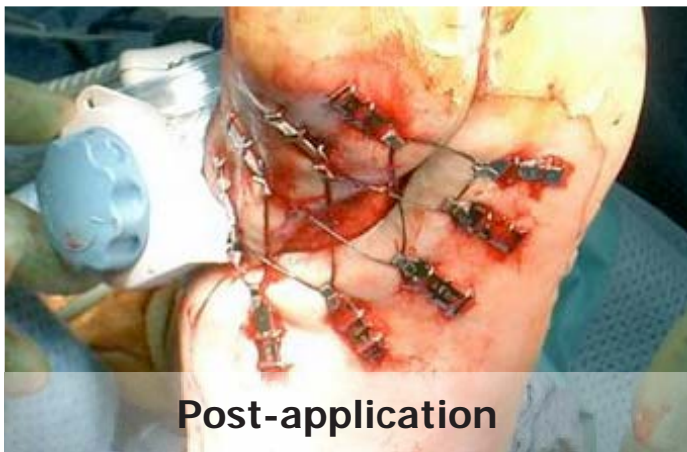

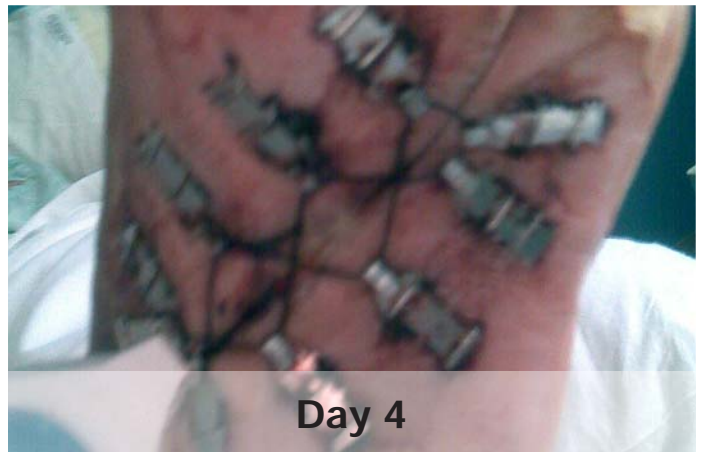

On day four the wound margins were completely approximated and the wound was prepared for closure.

DERMAClose[®] RC
Continuous External Tissue Expander

WOUNDCARE[™]
TECHNOLOGIES
"Expanding Your Clinical Options"

Expanding your clinical options

www.dermaclose.com • (800)896-0436